

J GIRON – P FAJADET

H, 46 ans

Douleurs cervico-thoraciques gauches
depuis plusieurs mois









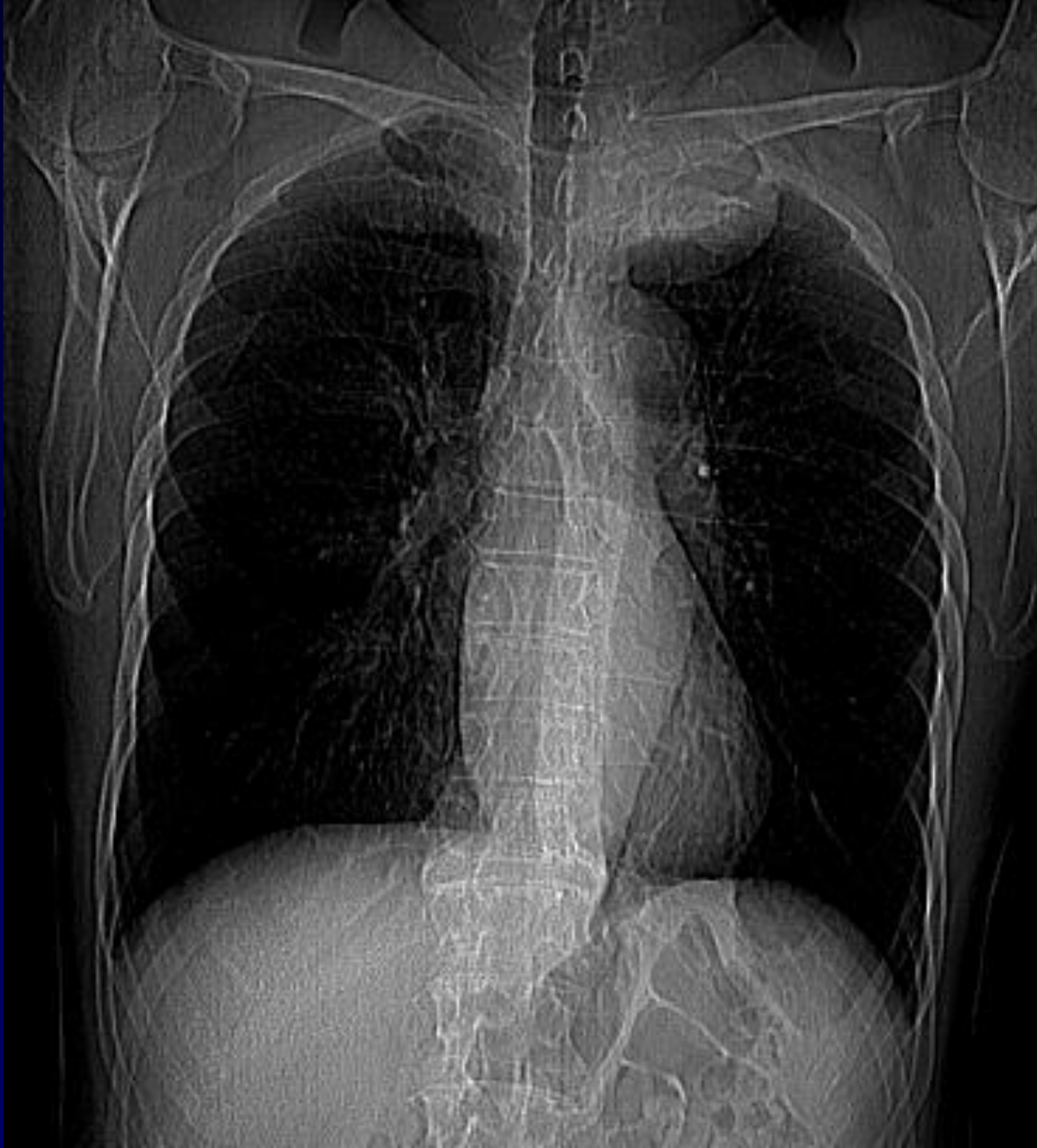

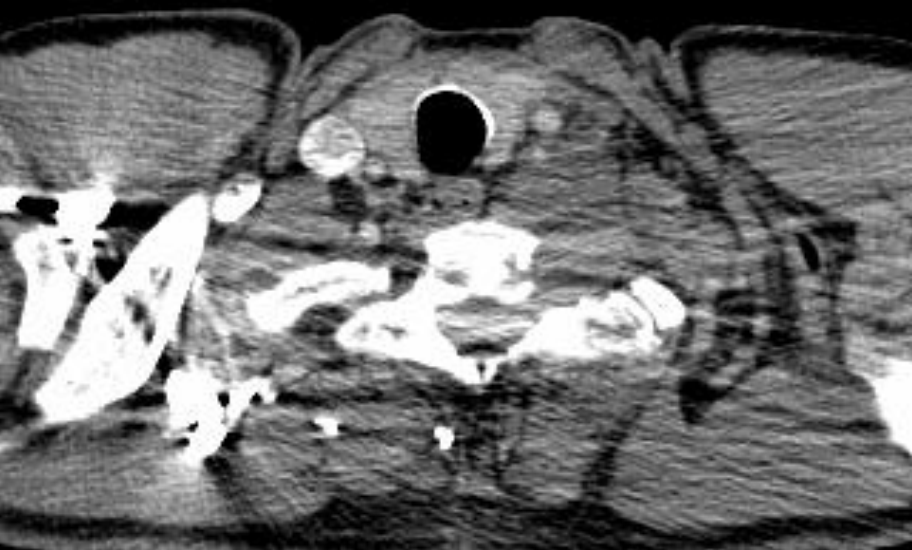

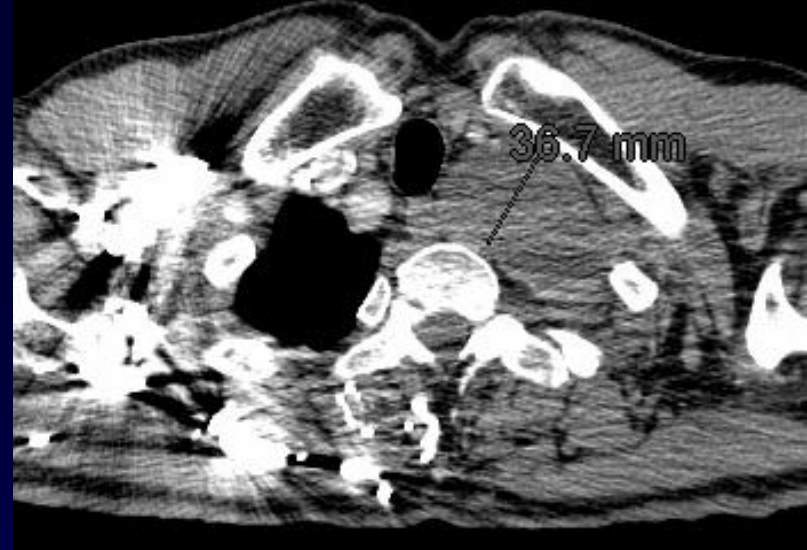

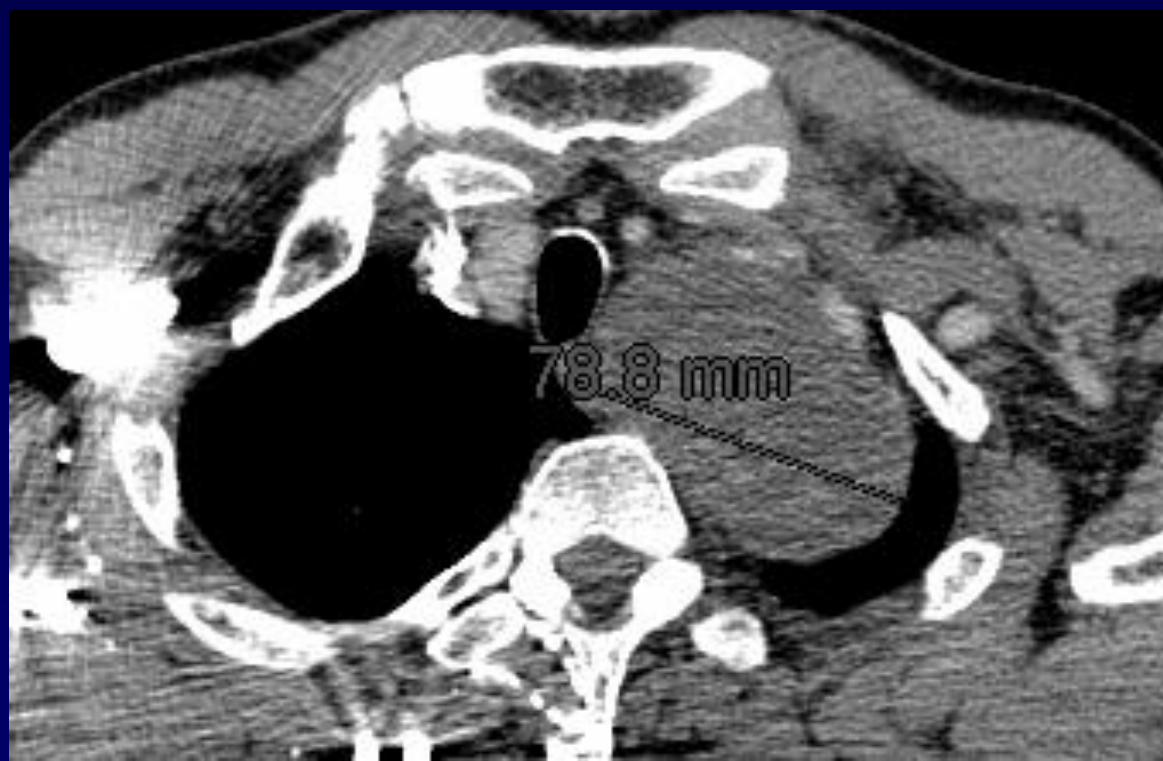

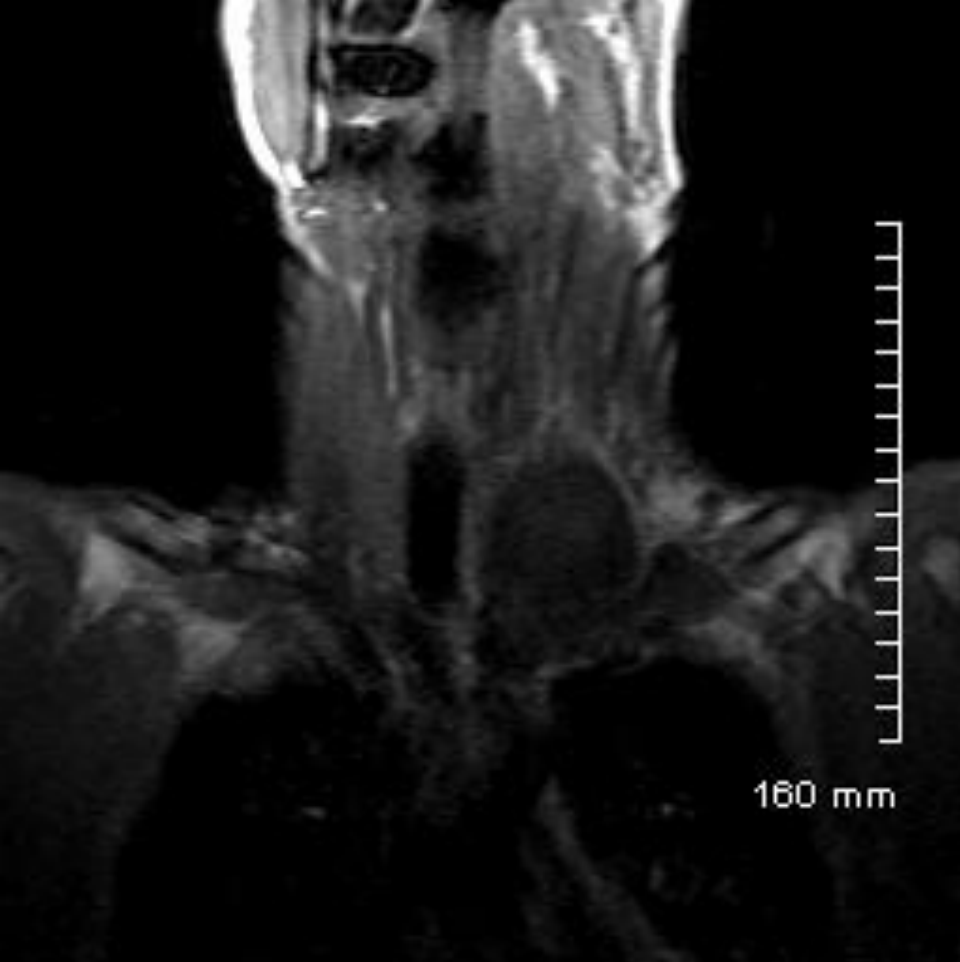

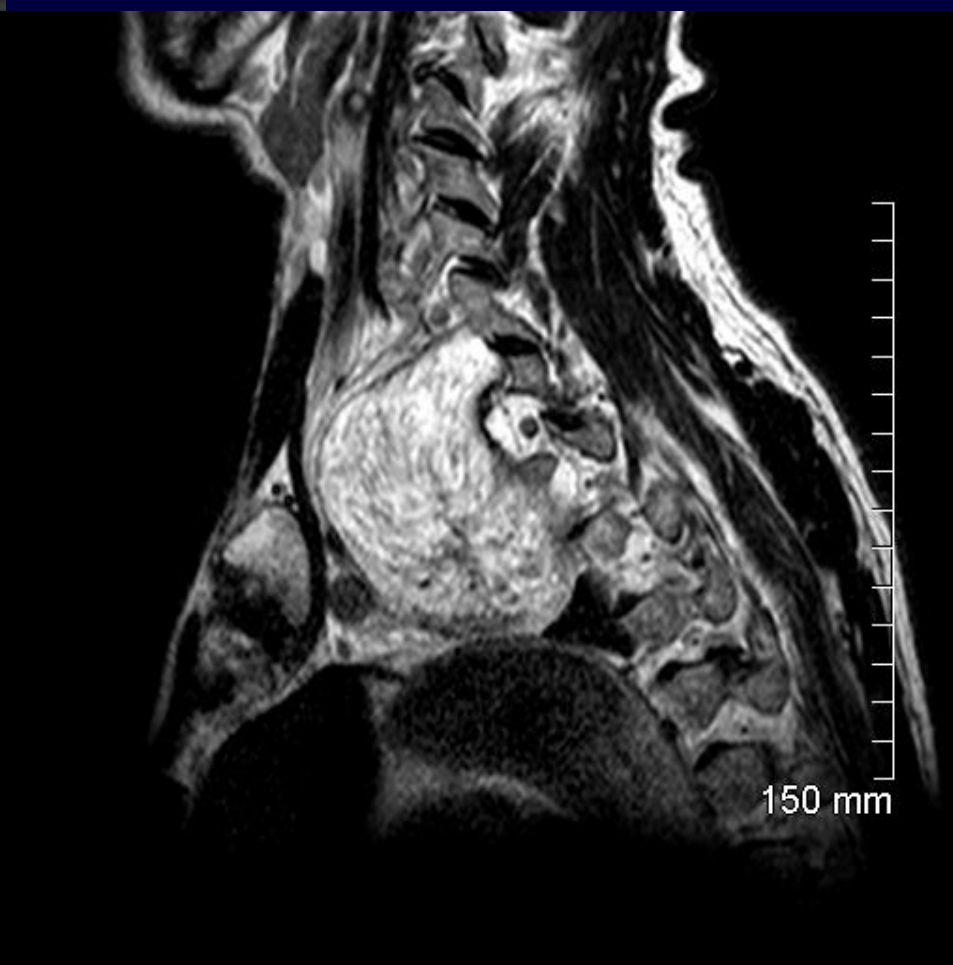

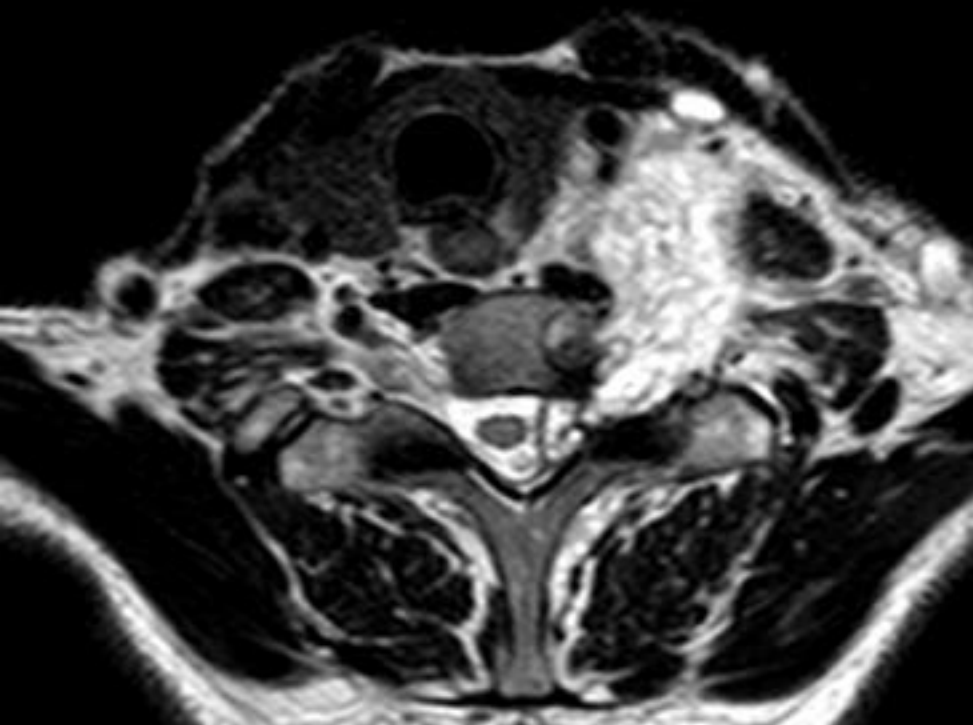

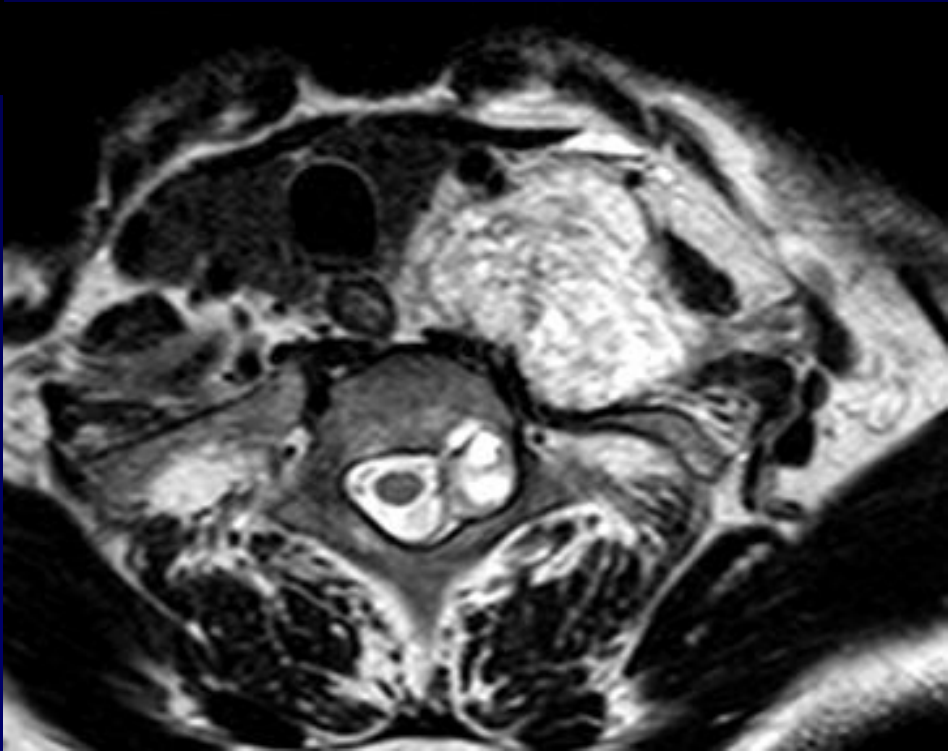

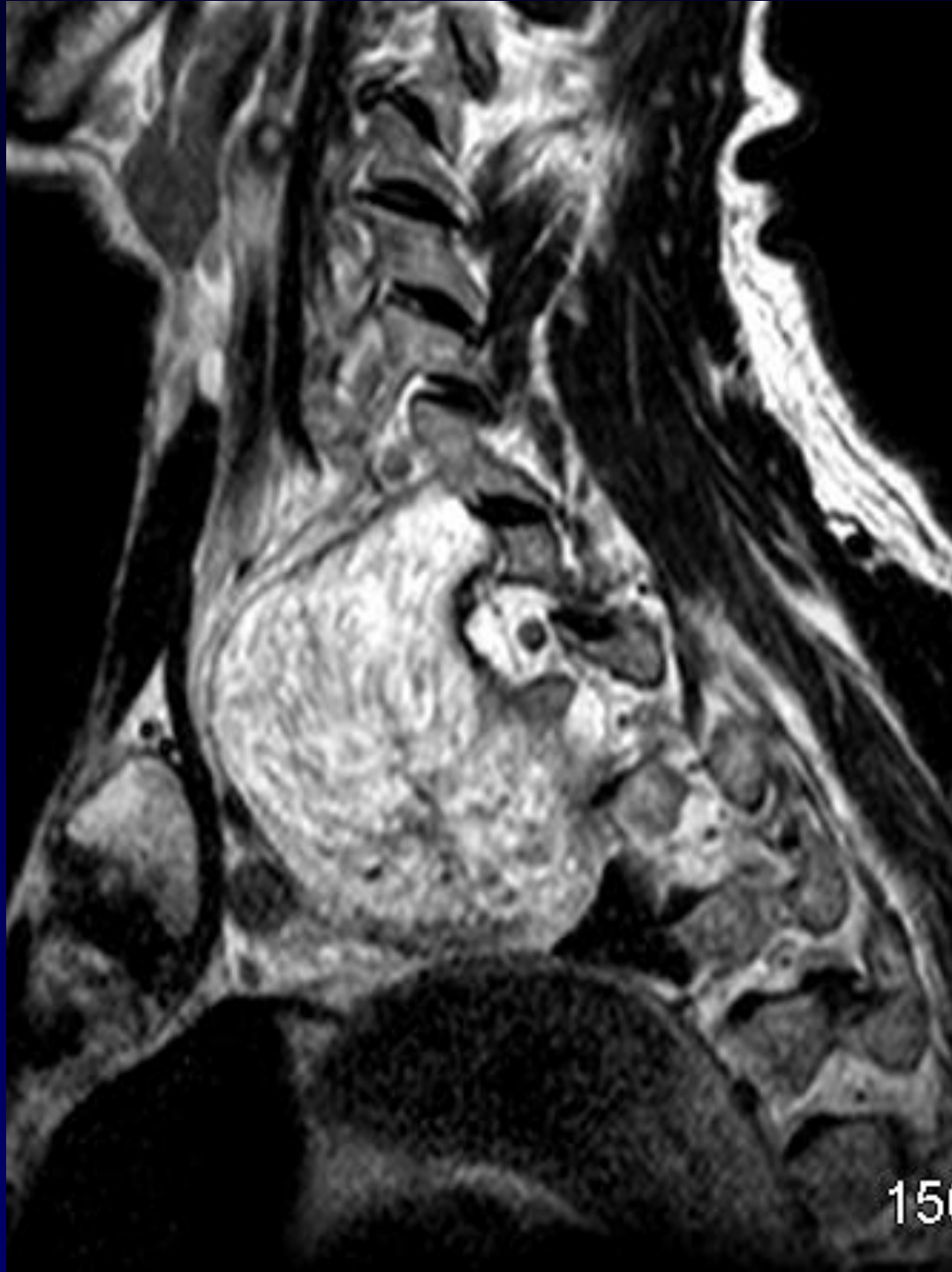

DIAGNOSTIC ?



POST - OP





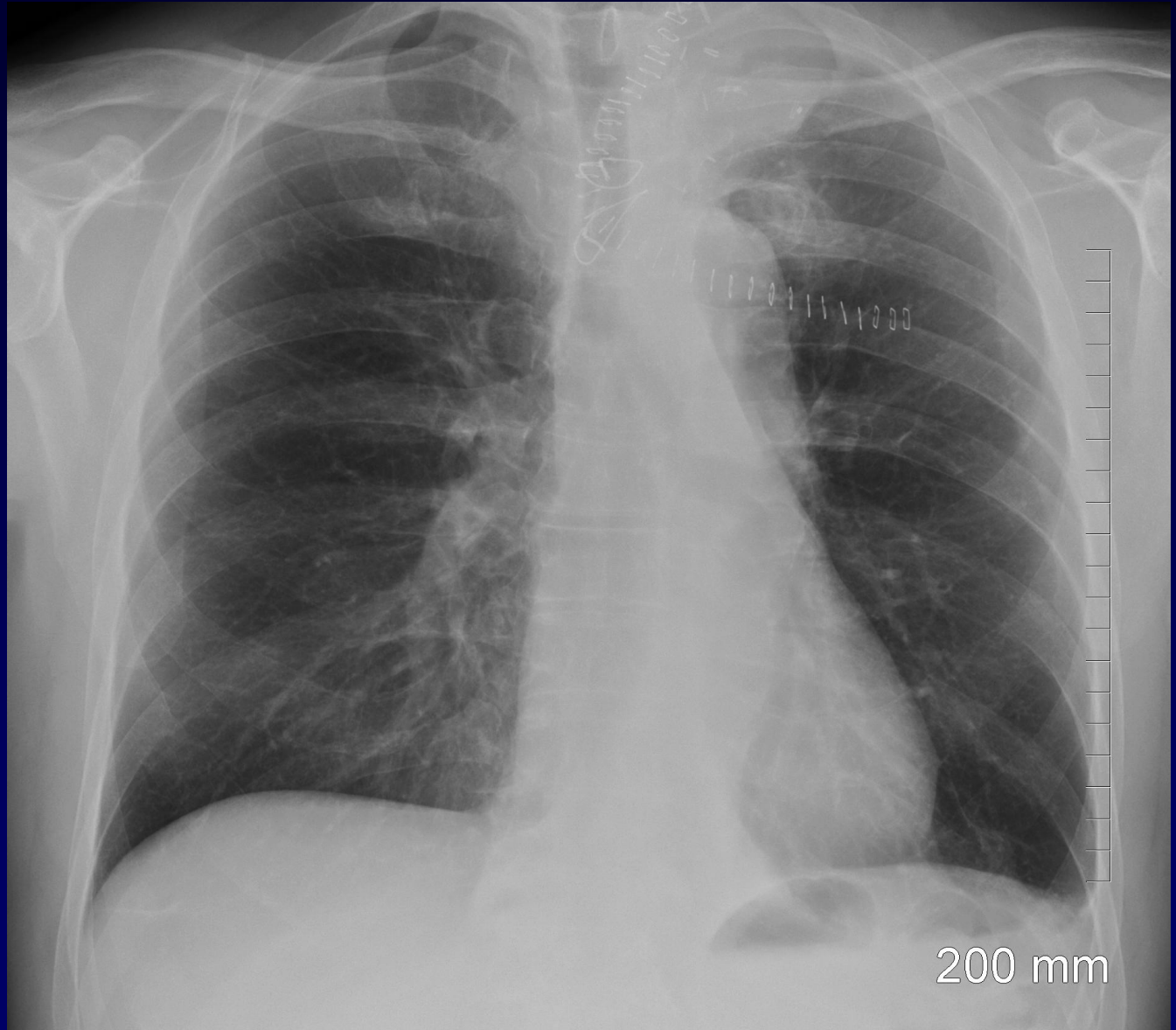

Diagnostic :

**Tumeur neurogène
cervico-médiastinale**



CONCLUSION

SCHWANNOME ENCAPSULE REMANIE. ABSENCE DE SIGNE DE MALIGNITE.

Le 26/09/2011





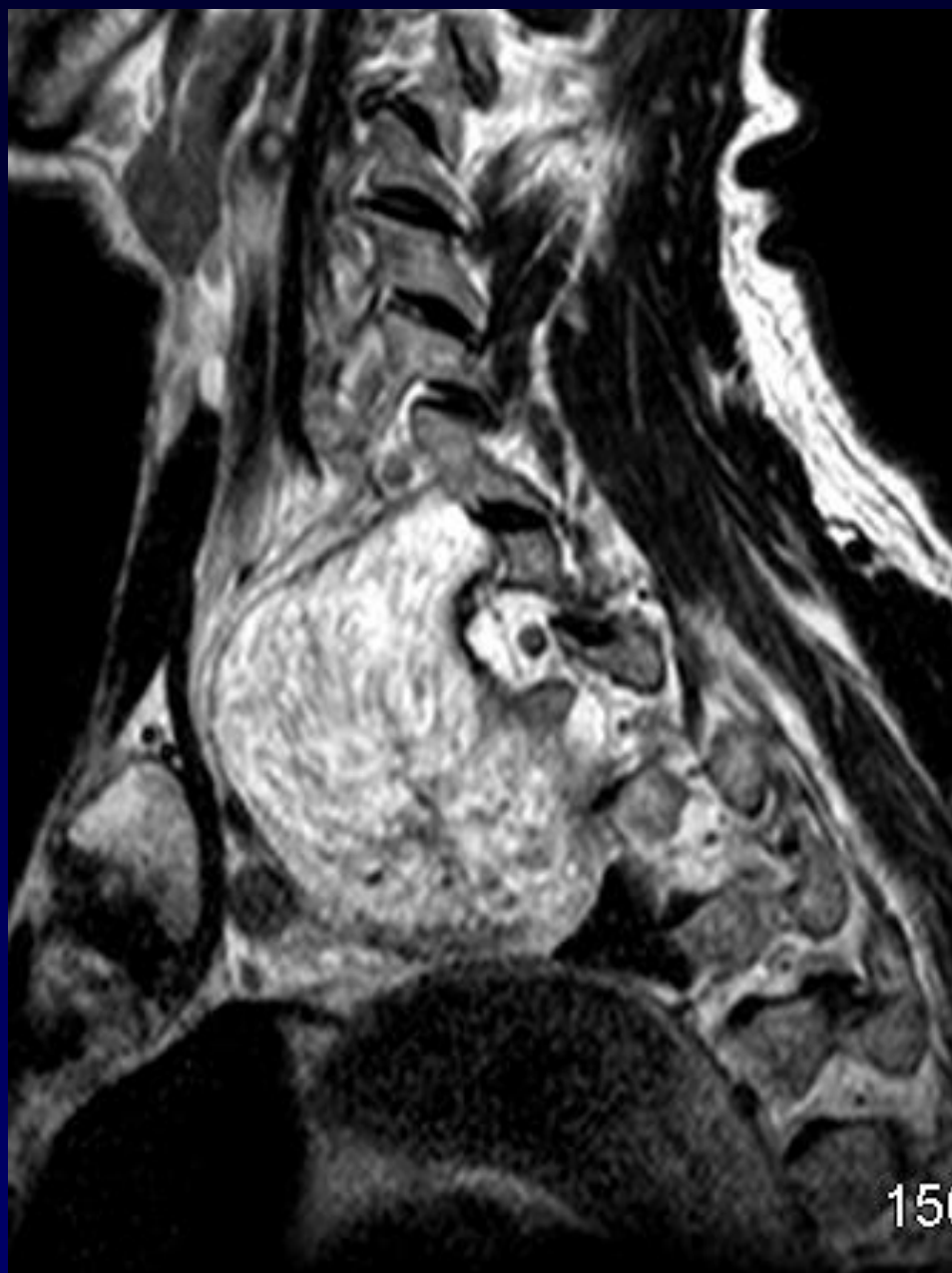

POST - OP





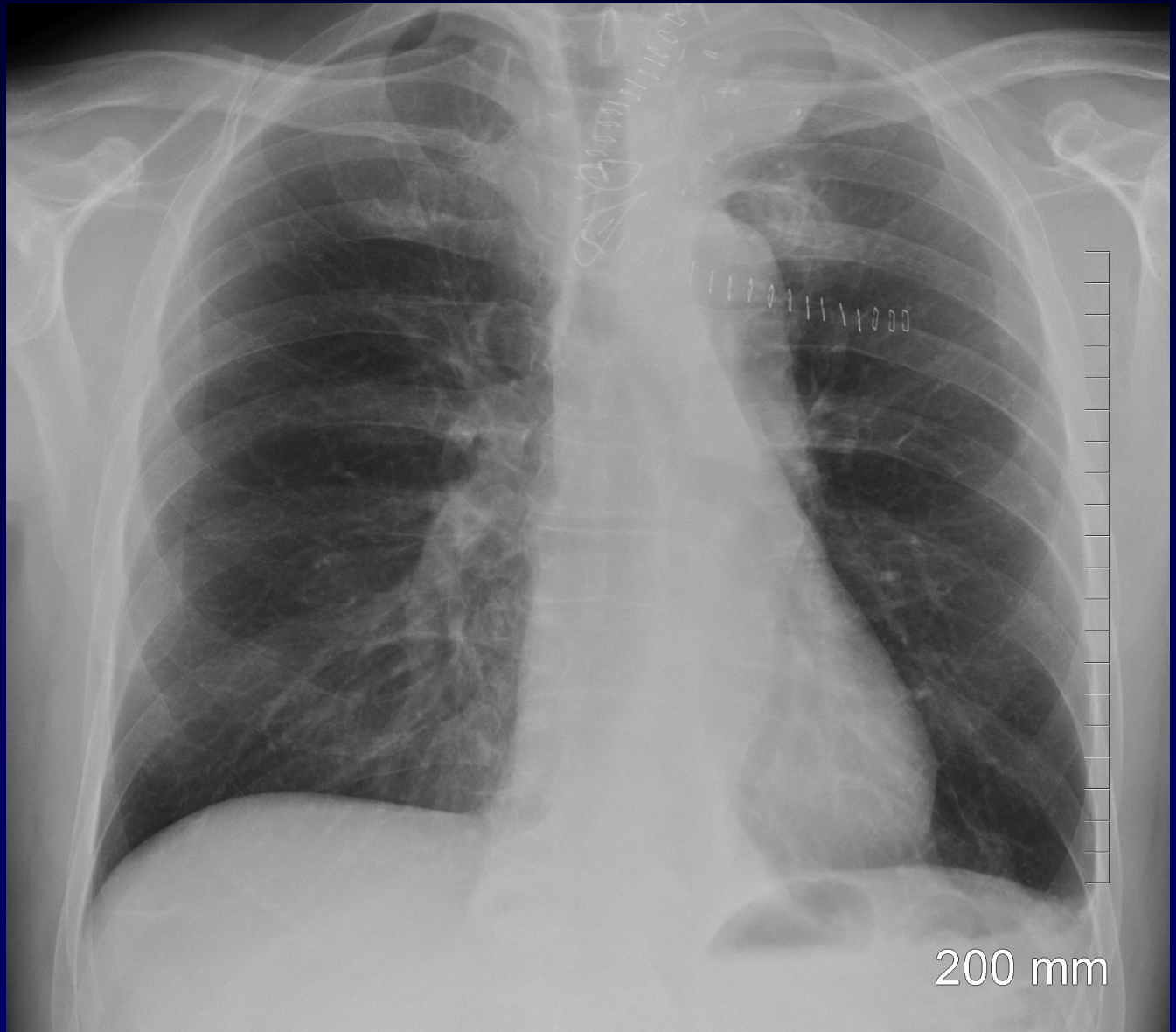

SUIVI :

**CHIRURGIE à 4 mains :
NEURO et THORACIQUE**

**Et dans ce cas :
incomplète au niveau intra-thécal**